



DIABETIC MACULAR EDEMA MANAGEMENT



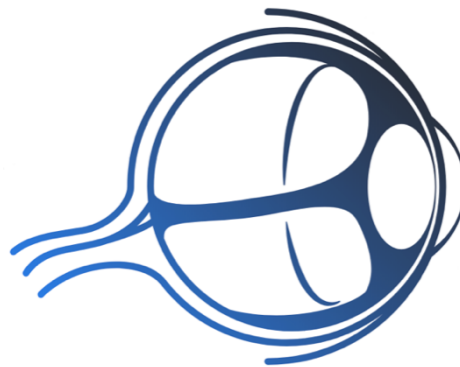

Eye Learn

All about the Eye

Dr. Krati Gupta

Dr. Saurabh Deshmukh

www.eyelearn.in

DME Rx



Eye Learn
All about the Eye





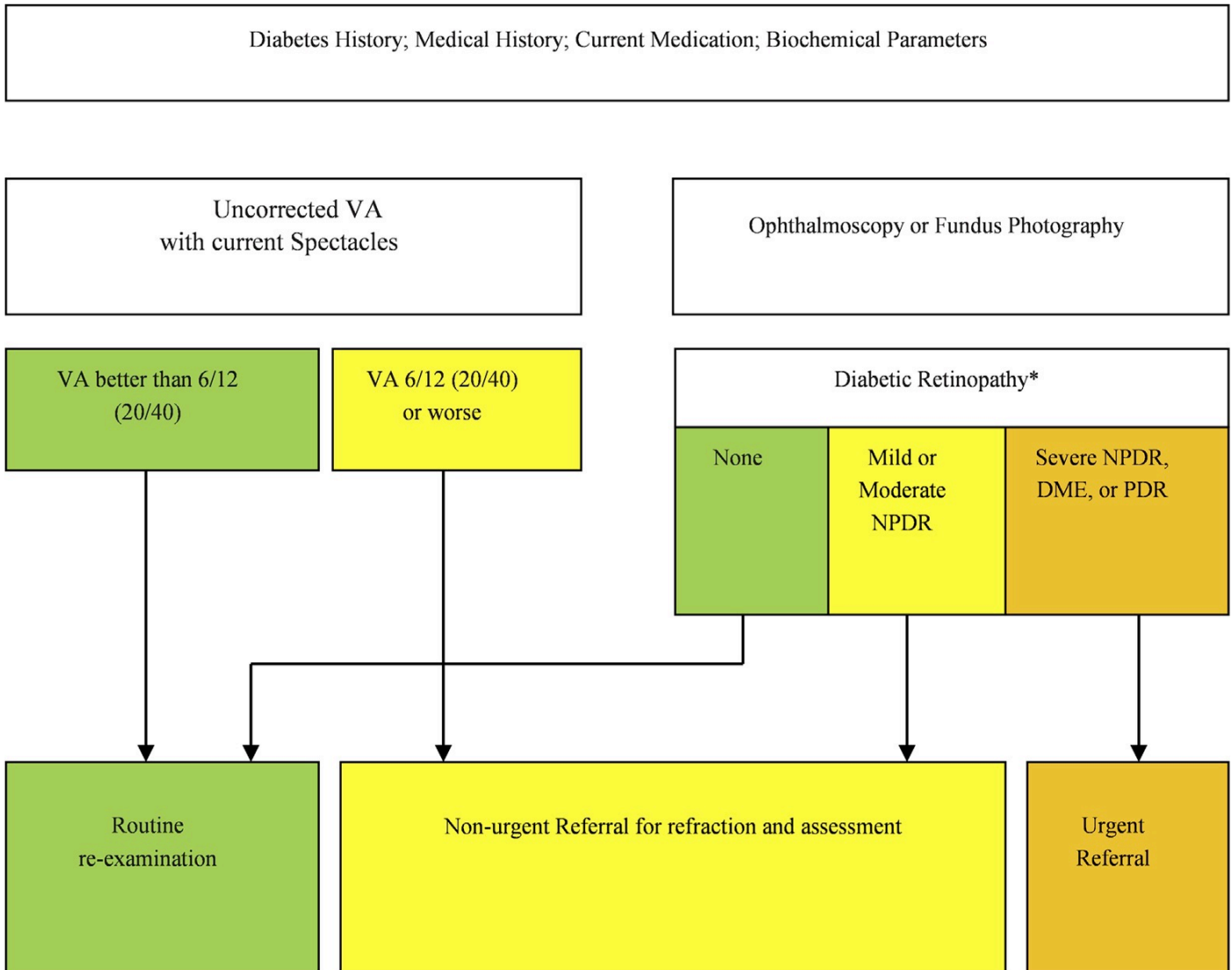

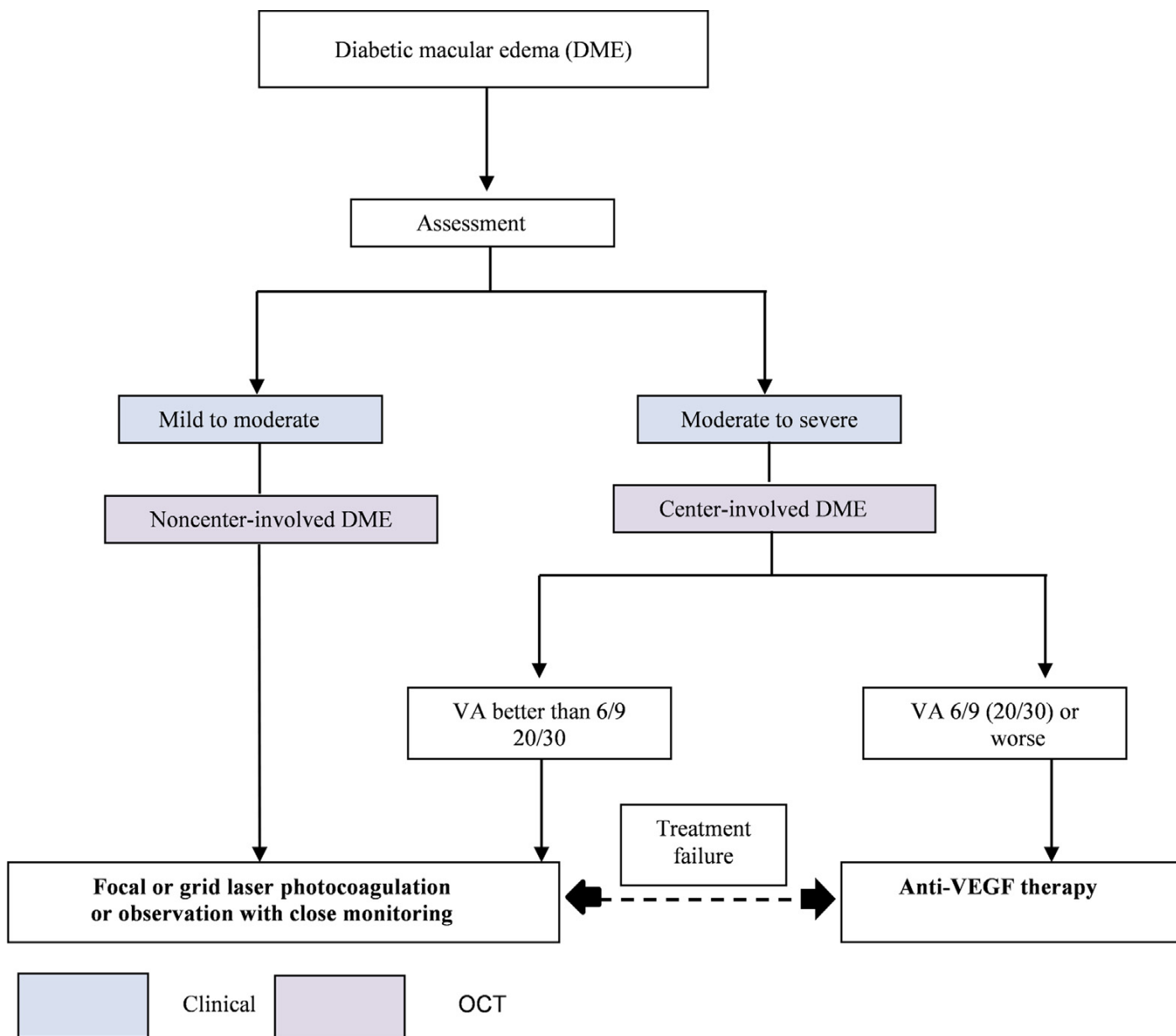

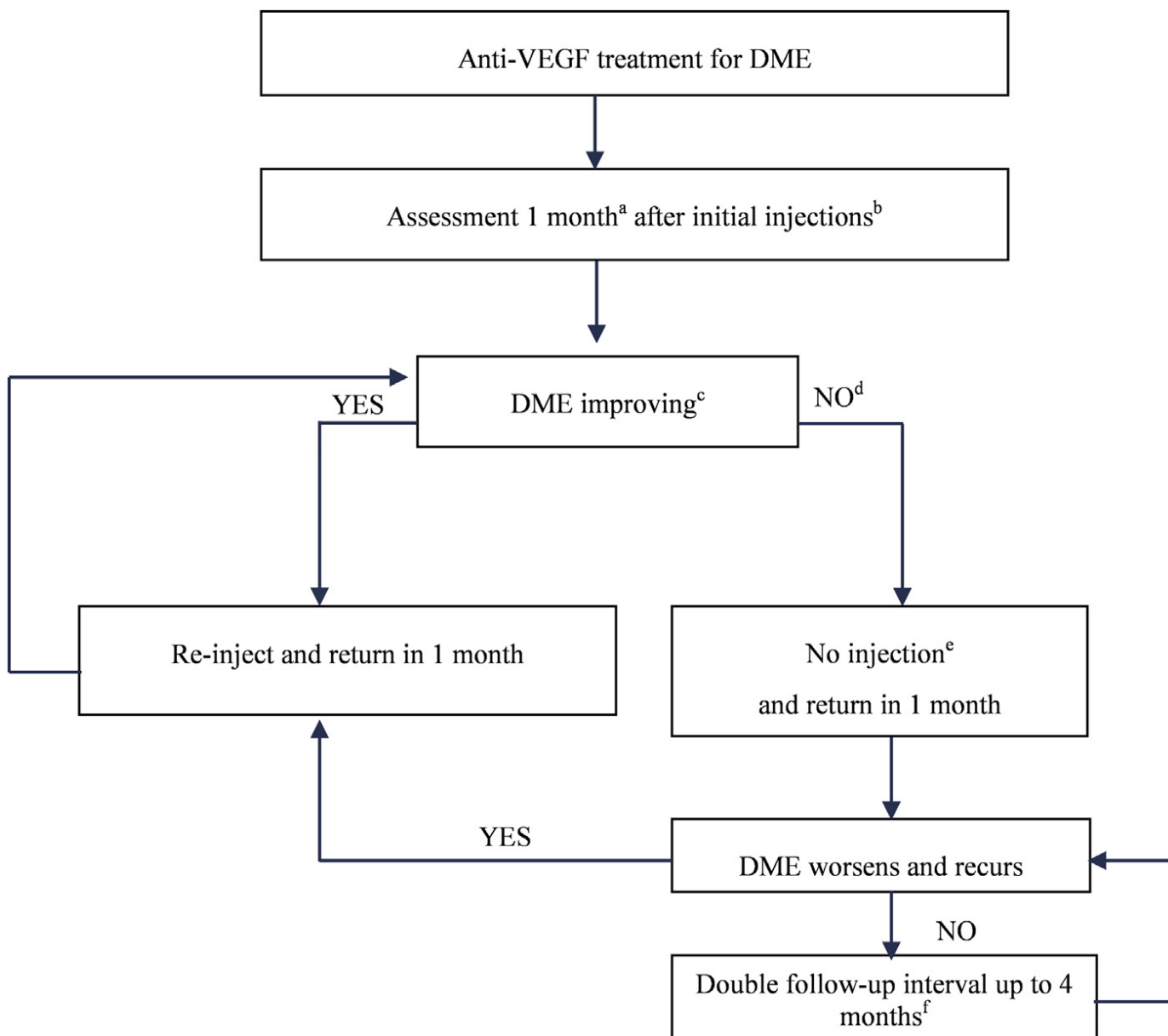

Figure 4

Cirrus SD-OCT HD 5-line raster scan revealing intraretinal edema and elevation in a patient with diabetic macular edema.

TABLE 1

FDA APPROVED TREATMENT FOR DIABETIC MACULAR EDEMA

MEDICATION

TRADE NAME	GENERIC NAME	DOSAGE	STUDY
LUCENTIS	RANIBIZUMAB	0.3-MG MONTHLY	RISE/RIDE
EYLEA	AFLIBERCEPT	2-MG EVERY 8 WKS AFTER 5 INITIAL MONTHLY INJECTIONS	VISTA/VIVID
OZURDEX	DEXAMETHASONE (DEX IMPLANT)	0.7-MG; RETREATMENT AFTER \geq 6 MONTHS FROM PREVIOUS TX	MEAD
ILUVIEN	FLUOCINOLONE ACETONIDE	0.19-MG LAST UP TO 36 MONTHS	FAME

www.eyelea